Anatomy Glass - Lower Extremities Slice - Knee Joint Slice



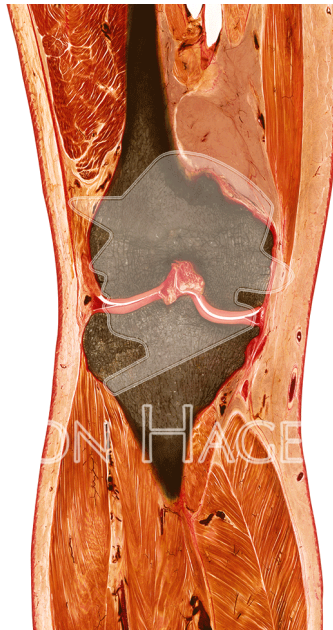

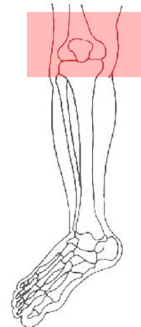

To this Anatomy Glass you get access to the anatomical annotation.

Knee Joint Slice

HG6701

Bones

- Femur
- Tibia

Ligaments, Tendons and Menisci

- Iliotibial Tract
- Lateral meniscus
- Anterior Cruciate Ligament
- Adductor Magnus Tendon
- Posterior Cruciate Ligament
- Medial Collateral Ligament
- Medial Meniscus
- Pes Anserinus - Sartorius
- Pes Anserinus - Gracilis
- Pes Anserinus - Semitendinosus

Muscles

- Vastus Lateralis
- Extensor Digitorum Longus
- Sartorius
- Popliteus
- Soleus
- Tibialis Posterior

Vessels and Nerves

- Superior Lateral Genicular Artery
- Inferior Lateral Genicular Artery
- Popliteal Vein
- Popliteal Artery
- Descending Genicular Artery
- Saphenous Branch
- Great Saphenous Vein
- Inferior Medial Genicular Artery

