## Silicone Plastinates - Head and Neck - **Whole Head and Neck**

---



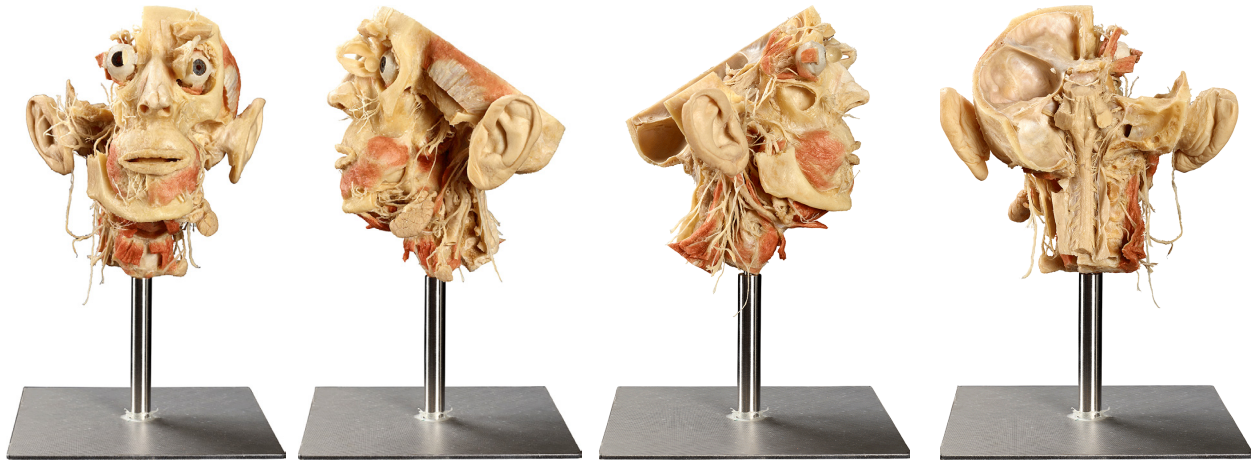

### **Whole Head an Neck with 12 Cranial Nerves**

HP0308

- cranial cavity shows brain stem with 12 pairs of cranial nerves
- on one side cranial nerves penetrate the dura mater
- on the other side the dura mater is removed, nerves enter openings
- deep dissection of the facial region shows exits of the cranial nerves
- contents of both orbital cavities displayed
- parasympathetic ganglions of the head displayed
- arteries and veins are removed
- neck dissection displays the organs and parapharyngeal space
- part of the spinal cord is exposed
- stand included

