



## Silicone Plastinates - Upper Extremity - **Rotator cuff**

---



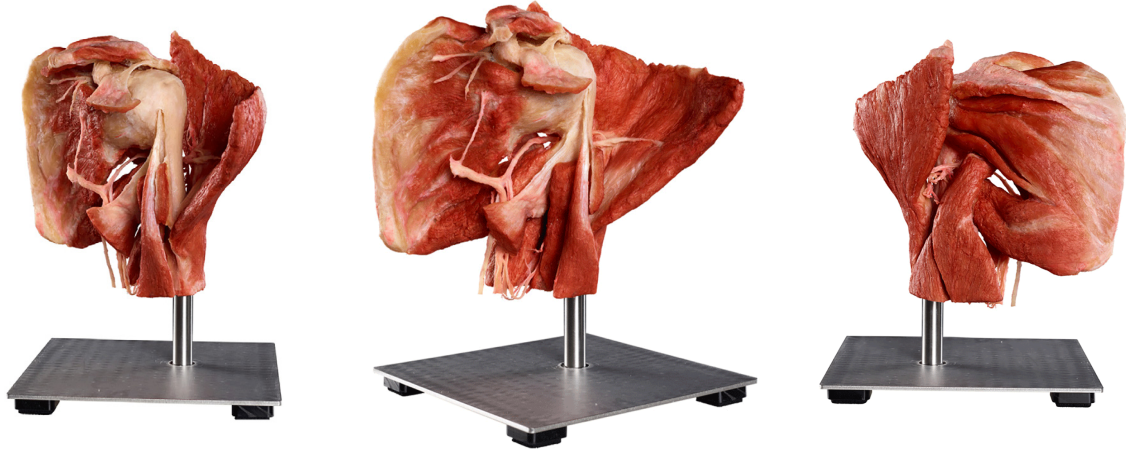

### **Rotator cuff**

HP0510

- scapula and proximal part of the humerus with attached muscles
- origin and insertion of rotator cuff muscles is clearly exposed
- joint capsule is intact
- deltoid muscle is separated from the origin and reflected
- display of the triangular and quadrangular spaces with contents
- stand included

